

SECTION EDITOR: WALTER W. TUNNESSEN, JR, MD

## Picture of the Month

Rajiv Kaddu, MD; Erawati V. Bawle, MD; Vasundhara Tolia, MD; Walter W. Tunnessen, Jr, MD

**A** 2-YEAR-OLD CHILD had a 4-month history of rectal bleeding with the passage of stool. His mother also had noted an asymptomatic, enlarging mass on his anterior abdominal wall for the same period of time. His medical history was notable for the transrectal removal of an intestinal polyp when the child was 15 months old. A large head size had been noted since birth. His development was delayed with motor and cognitive skills performance at 14 to 16 months at age 24 months.

*From the Departments of Pediatrics (Drs Kaddu and Tolia) and Division of Medical Genetics and Metabolic Disorders (Dr Bawle), Children's Hospital of Michigan, Wayne State University, Detroit, and the American Board of Pediatrics, Chapel Hill, NC (Dr Tunnessen).*

Prominent physical findings included macrocephaly, with a head circumference of 56 cm (6 SD higher than the mean for age), occipital prominence, and 3 firm, subcutaneous, bony projections from the skull. Examination of the skin revealed a 3-cm café au lait patch on the left leg, multiple pigmented macules on the penis (**Figure 1**), and a verrucous plaque, 5 × 3 cm, on the posterior thigh above the popliteal fossa. A 2.5 × 2.5-cm soft, nontender mass was palpable in the anterior abdominal wall tissues (**Figure 2**). The joints demonstrated hyperextensibility. Examination of the child's mother revealed no physical abnormalities. The father was reportedly healthy. Findings from a biopsy of the soft tissue abdominal wall mass were interpreted as a lipoma.

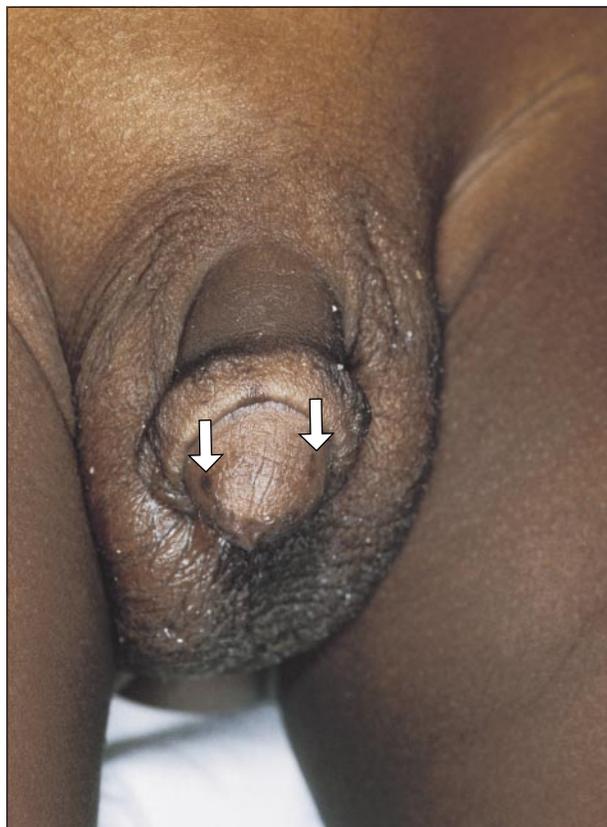

Figure 1.



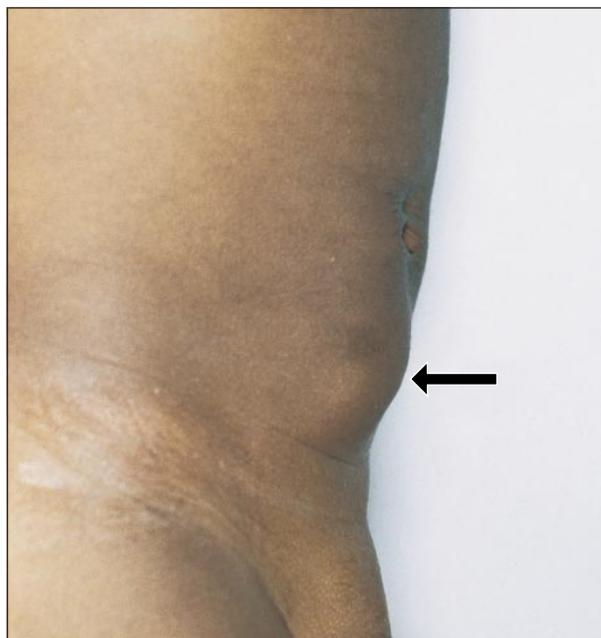

Figure 2.

# Denouement and Discussion

## Bannayan-Ruvalcaba-Riley Syndrome

**Figure 1.** The skin of the penis is freckled.

**Figure 2.** A subcutaneous lipoma is present in the lower abdominal wall.

The Bannayan-Ruvalcaba-Riley (BRR) syndrome had been thought to be 3 separate disorders until the overlapping findings were considered to represent one syndrome.<sup>1</sup> Bannayan<sup>2</sup> described a child with congenital macrocephaly and multiple lipomatosis and angiomas involving the skin and visceral tissues in 1971. Riley and Smith<sup>3</sup> reported a syndrome consisting of macrocephaly, multiple cutaneous hemangiomas, and pseudopapilledema, with an apparent autosomal dominant pattern of inheritance, in 1960. Ruvalcaba et al<sup>4</sup> noted the association of macrocephaly, intestinal polyposis, and pigmented penile lesions in 1980.

### CLINICAL FEATURES

Macrocephaly is a prominent feature of BRR syndrome. The head circumference is at least 2.5 SD higher than the mean for age, and the brain has normal ventricular size. Down-slanting palpebral fissures and ocular hyper-telorism may be present as well as pseudopapilledema and prominent corneal nerves.

Cutaneous abnormalities include lipomas and hemangiomas, as well as mixed vascular-lymphatic-adipose tumors. Although these tumors are most commonly discrete, intracranial, visceral, and osseous lesions have been described, which sometimes are infiltrative.<sup>5</sup> Pigmented macules, resembling freckles, on the skin of the shaft and glans penis are present in most males with this syndrome. Café au lait spots, acanthosis nigricans-like lesions, and wart-like lesions of the face have also been described. Almost 50% of patients with BRR syndrome develop hamartomatous polyps of the intestine, usually limited to the distal ileum and colon.<sup>1</sup> The polyps may be associated with rectal bleeding or intussusception.

Although infants with BRR syndrome appear large at birth, the head circumference appears to account for apparent increase in total body mass and length.<sup>6</sup> Approximately one half of the patients described have had mild to severe mental deficiency and/or speech delay, and 25% have had seizures.<sup>1</sup> Hypotonia is common and is associated with a lipid storage myopathic process of the proximal muscles in approximately 60% of patients.<sup>1</sup> Common skeletal system abnormalities include joint hyperextensibility, scoliosis, and pectus excavatum. Auto-immune thyroiditis seems to be part of the clinical spectrum of the disorder.<sup>1</sup>

### MOLECULAR BIOLOGY

The inheritance of BRR is in an autosomal dominant pattern. Germline mutations in the PTEN (phosphatase and tensin homolog deleted on chromosome 10) locus mapped to chromosome 10q23.3 have been reported in patients

with this syndrome.<sup>6</sup> It is interesting that the same germline mutation has been described in patients with Cowden disease, a disorder that shares some features of BRR syndrome.<sup>6</sup> The BRR syndrome and Cowden disease may represent variable manifestations of mutations of the same gene.<sup>7</sup> A proposal has been made to encompass these disorders under the acronym PTEN-MATCHS (macrocephaly and myopathy, thyroid disease, cancer, hamartomata, and skin abnormalities).<sup>6</sup>

### TREATMENT AND PROGNOSIS

The treatment of patients with BRR is usually symptomatic. Gastrointestinal polyps may require removal, and surveillance of the gastrointestinal tract should be considered. There is a predisposition to cancer of the breast, prostate, and thyroid in Cowden disease. A similar predisposition for the development of malignant tumors in BRR syndrome during adulthood is possible, suggesting that affected children should have regular medical follow-up.

Accepted for publication March 13, 2000.

Reprints: Vasundhara Tolia, MD, Division of Gastroenterology, Children's Hospital of Michigan, 901 Beaubien Blvd, Detroit, MI 48201.

### REFERENCES

1. Gorlin RJ, Cohen MM Jr, Condon LM, Burke BA. Bannayan-Riley-Ruvalcaba syndrome. *Am J Med Genet.* 1992;44:307-314.
2. Bannayan GA. Lipomatosis, angiomas, and macrencephalia: a previously undescribed congenital syndrome. *Arch Pathol.* 1971;92:1-5.
3. Riley HD, Smith WR. Macrocephaly, pseudopapilledema and multiple hemangiomas: a previously undescribed hereditary familial syndrome. *Pediatrics.* 1960;26:293-300.
4. Ruvalcaba RHA, Myhre S, Smith DW. Sotos syndrome with intestinal polyposis and pigmentary changes of the genitalia. *Clin Genet.* 1980;18:413-416.
5. Klein JA, Barr RJ. Bannayan-Zonana syndrome associated with lymphangiomyomatous lesions. *Pediatr Dermatol.* 1990;7:48-53.
6. DiLiberti JH. Inherited macrocephaly-hamartoma syndromes. *Am J Med Genet.* 1998;79:284-290.
7. Perriard J, Saurat J-H, Harms M. An overlap of Cowden's disease and Bannayan-Riley-Ruvalcaba syndrome in the same family. *J Am Acad Dermatol.* 2000;42:348-350.

### Submissions

The Editors welcome contributions to *Pathological Case of the Month*, *Picture of the Month*, and *Radiological Case of the Month*. Those who wish to contribute should send their manuscripts to Dr Gilbert-Barness (*Pathological Case of the Month*), Department of Pathology, Tampa General Hospital, University of South Florida, Davis Island, Tampa, FL 33606; Dr Tunnessen (*Picture of the Month*), The American Board of Pediatrics, 111 Silver Cedar Ct, Chapel Hill, NC 27514-1651; or Dr Wood (*Radiological Case of the Month*), KAM 211, USC-HSC, 1975 Zonal Ave, Los Angeles, CA 90089-9024. Articles and photographs accepted for publication will bear the contributor's name. There is no charge for reproduction and printing of color illustrations.